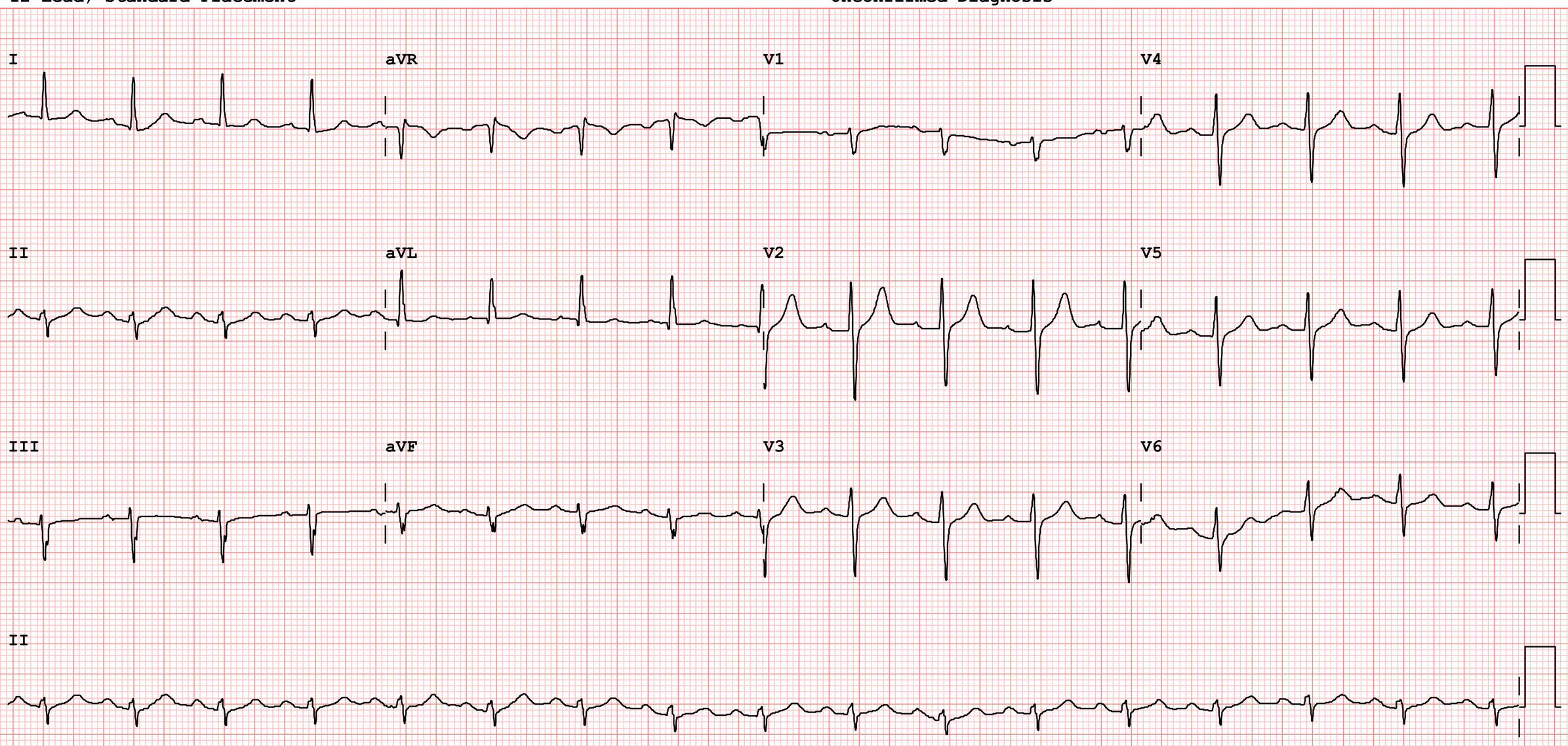
GANDU UPPALAIAH 10/06/2022 17:25:08

60 Years Male SRINIVASA HEART CENTRE,HNK,WGL.

Rate	100	. SINUS TACHYCARDIA.....rate> 99
RR	600	. BORDERLINE LEFT AXIS DEVIATION.....QRS axis (-15,-29)
PR	176	. ABNORMAL R-WAVE PROGRESSION, LATE TRANSITION.....QRS area<0 in V5/V6
QRSD	90	. BASELINE WANDER IN LEAD(S) V5
QT	334	
QTcB	431	
QTcF	396	
--AXIS--		
P	43	
QRS	-26	
T	40	

- BORDERLINE ECG -

12 Lead; Standard Placement Unconfirmed Diagnosis



Device: Speed: 25 mm/sec Limb: 10 mm/mV Chest: 10.0 mm/mV F 60~ 0.15-150 Hz 100B CL P?